ORIGINAL ARTICLE

Open Access

Check for updates

Short-term perfluorocarbon liquid tamponade in choroidal melanoma endoresection

Hany S. Hamza and Ayman G. Elnahry^{*}

Abstract

Purpose: To report the use of short-term perfluorocarbon liquid (ST-PFCL) tamponade following choroidal melanoma endoresection.

Methods: Patients with medium to large choroidal melanomas not amenable to primary Ruthenium-106 brachytherapy underwent choroidal melanoma endoresection following gamma knife radiosurgery. During surgery, a complete vitrectomy was performed followed by PFCL injection, then a retinectomy with endoresection of the melanoma and underlying choroid was done. Complete PFCL filling was then achieved, and laser barrage surrounding the retinectomy was done. A Ruthenium-106 plaque was then inserted. Postoperatively, supine positioning was maintained for three days followed by plaque and PFCL removal with silicone oil injection. Several months later, silicone oil was removed.

Results: Four eyes of 4 patients underwent endoresection with ST-PFCL tamponade. Mean height of tumor was 8.6 ± 0.85 mm, while mean maximal basal diameter was 11.5 ± 1.1 mm. Mean preoperative logMAR best corrected visual acuity (BCVA) was 1.76 ± 0.18 . All patients underwent preoperative gamma knife radiosurgery and postoperative brachytherapy. There were no major intraoperative or postoperative complications. All patients underwent silicone oil injection with PFCL/plaque removal after 3 days, while silicone oil was removed after 4 ± 1.2 months. Mean postoperative logMAR BCVA 3 months following oil removal was 0.89 ± 0.22 (p=0.02). Mean follow-up duration was 17 ± 2.8 months. No patient developed local tumor recurrence, distant metastases, or vitreoretinal complications by final visit.

Conclusion: ST-PFCL tamponade may reduce the risk of intraoperative and postoperative complications associated with choroidal melanoma endoresection.

Keywords: Choroidal melanoma, Brachytherapy, Endoresection, Vitrectomy, Perfluorocarbon liquid

Introduction

Endoresection of choroidal melanoma involves removal of the tumor using the vitreous cutter. This technique has been advocated for large choroidal melanomas not amenable to brachytherapy, tumors where radiotherapy is

*Correspondence: ayman_elnahri@hotmail.com

Department of Ophthalmology, Faculty of Medicine, Cairo University, Kasr Alainy Street, Cairo 11956, Egypt likely to result in optic neuropathy or maculopathy, and following radiation treatment to prevent toxic tumor syndrome [1–4].

Choroidal melanoma endoresection can be performed solely or in combination with preoperative radiotherapy and/or adjuvant brachytherapy [1-4]. Complications of endoresection include intraoperative bleeding in most cases, postoperative retinal detachment (RD) commonly due to proliferative



© The Author(s) 2022. **Open Access** This article is licensed under a Creative Commons Attribution 4.0 International License, which permits use, sharing, adaptation, distribution and reproduction in any medium or format, as long as you give appropriate credit to the original author(s) and the source, provide a link to the Creative Commons licence, and indicate if changes were made. The images or other third party material in this article are included in the article's Creative Commons licence, unless indicated otherwise in a credit line to the material. If material is not included in the article's Creative Commons licence and your intended use is not permitted by statutory regulation or exceeds the permitted use, you will need to obtain permission directly from the copyright holder. To view a copy of this licence, visit http://creativecommons.org/licenses/by/4.0/. The Creative Commons Public Domain Dedication waiver (http://creativecommons.org/publicdomain/zero/1.0/) applies to the data made available in this article, unless otherwise stated in a credit line to the data.

vitreoretinopathy (PVR), local tumor recurrence, and fatal air embolism following fluid-air exchange [1, 5].

Perfluorocarbon liquids (PFCL) are heavier-thanwater liquids that are mainly used intraoperatively to reattach and stabilize the retina but have also been safely used as a short-term postoperative tamponade in various retinal pathologies [6]. Among their many unique properties is their immiscibility with blood, allowing confinement of intraocular bleeding [7].

Herein, we report the use of short-term PFCL tamponade following choroidal melanoma endoresection, discuss advantages and possible limitations of this novel technique, and report its results in 4 eyes of 4 consecutive patients.

Methods

Following an average of 5 days after stereotactic gamma knife radiosurgery, patients underwent standard 3 port 23G pars plana vitrectomy (PPV) with phacoemulsification. Core vitrectomy, followed by triamcinolone-assisted posterior vitreous detachment, were first performed (Fig. 1A). This was followed by PFCL (Perfluoro-n-octane, FCI S.A.S, Paris, France) injection at the posterior pole to reattach and stabilize the macula. Diathermy was applied to coagulate retinal vessels, then using the vitrectomy probe, retinectomy with complete endoresection of the choroidal melanoma and underlying choroid down to the sclera was done (Fig. 1B). A cuff of seemingly normal choroid surrounding the tumor was also removed as a safety margin [1]. Hypotensive anesthesia was started around 5 min prior to endoresection and elevation of the intraocular pressure (IOP) up to 75 mmHg was done immediately prior to endoresection to ensure brief nonperfusion of the central retinal artery (CRA) and then later on as needed to decrease bleeding. Intermittent periods of CRA reperfusion, however, were also allowed during the endoresection. A complete PFCL fill was then achieved, and laser barrage surrounding the retinectomy was done (Fig. 1C). A Ruthenium-106 plaque was then inserted over the tumor bed for brachytherapy. Postoperatively, the patient was maintained in the supine position, or on his side, depending on the site of the resected tumor, so that the area of resection is most dependent under PFCL for 3 days, then the plaque was removed (after an average dose of 120 Gy was delivered to a depth of 2 mm) and air-PFCL exchange followed by silicone oil (SO) injection was done (Fig. 1D). Several months later, the SO was removed (see Additional file 1: Video S1, showing the detailed surgical steps).

Results

Four eyes of 4 patients with medium to large choroidal melanomas not amenable to Ruthenium-106 brachytherapy (the only isotope available in Egypt), due to insufficient radiation dose deliverable to the tumor apex, and who refused enucleation underwent choroidal melanoma endoresection with short-term PFCL tamponade. All patients signed a written informed consent to undergo the procedure. Their preoperative characteristics are summarized in Table 1. The mean \pm SD age of patients was 52 ± 13.2 years. The mean height of the tumor was 8.6 ± 0.85 mm (Range: 7.8–10 mm), while the mean maximal basal diameter was 11.5 ± 1.1 mm (Range: 10-13 mm). The mean preoperative logMAR best corrected visual acuity (BCVA) was 1.76 ± 0.18 . All patients underwent preoperative gamma knife radiosurgery and postoperative adjuvant brachytherapy (Ruthenium-106). There were no major intraoperative or postoperative complications in any patient. Radioactive plaque removal followed by air-PFCL exchange and silicone oil injection was done 3 days after the operation in all patients, while the SO was removed after a mean of 4 ± 1.2 months. The mean postoperative logMAR BCVA 3 months following silicone oil removal was 0.89 ± 0.22 (p=0.02). The mean central macular thickness as measured by optical coherence tomography 6 months following oil removal was $221 \pm 20 \ \mu m$ (Fig. 2). The mean duration of follow up was 17 ± 2.8 months. During the follow-up period, no patient developed local tumor recurrence, distant metastases, or vitreoretinal complications such as retinal traction or detachment (Fig. 2).

Discussion

Short-term PFCL tamponade has been lately used in the treatment of various challenging retinal pathologies [6, 8, 9]. Several unique properties make PFCL an especially effective tamponade. These include its higher-than-water density, high interfacial tension, and optical clarity. One property that is particularly unique to PFCL which is relevant to the currently reported technique is its immiscibility with blood. Following endoresection of choroidal melanomas, bleeding from the surrounding choroidal vessels is universal [1] and, although controllable intraoperatively in most cases, usually continues into the postoperative period. After tumor resection, attempts of direct PFCL-SO exchange may result in brief periods of hypotony that may lead to further bleeding which is then difficult to remove in the presence of silicone oil. This results in the formation of a blood clot that becomes adherent to the underlying retina which usually becomes organized with resultant PVR, retinal traction, and RD. This may be due to the inability of SO to effectively tamponade the bleeding site, owing to its lower-than-water density, and

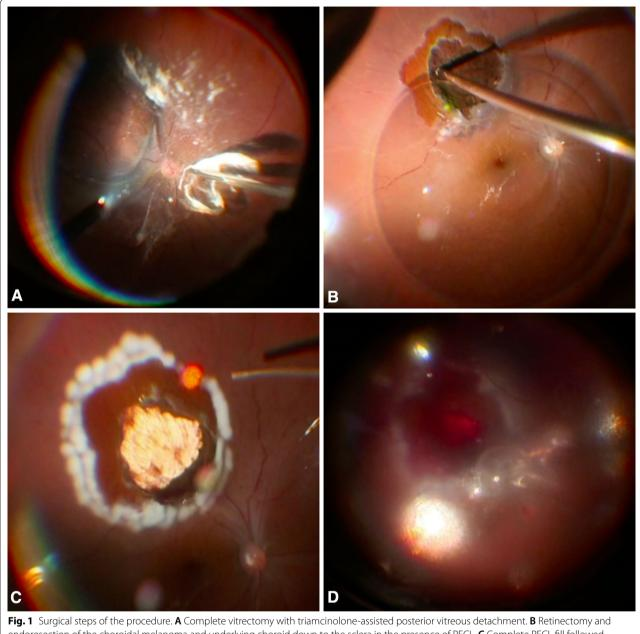

endoresection of the choroidal melanoma and underlying choroid down to the sclera in the presence of PFCL. **C** Complete PFCL fill followed by laser barraging of the retinectomy. **D** Three days later, PFCL is removed and silicone oil is injected. Note the stable blood clot overlying the pseudocoloboma

due to its increased emulsification rate in the presence of blood components [10]. Indeed, in a long term follow-up study of 71 cases of choroidal melanoma endoresection with SO tamponade in the United Kingdom, epiretinal membranes developed in 13% of eyes, while RD developed in 22% of eyes, 44% of them due to vitreoretinal scar formation. Furthermore, two cases were enucleated due to extensive PVR [1]. In another larger series of 200 cases of choroidal melanoma endoresection in Germany, 15.5% of eyes required revision PPV due to the development of complex RD after SO removal [4]. Alternatively, fluidair exchange can be performed prior to SO injection to maintain a high IOP and decrease the risk of bleeding, however, this has been associated with fatal air embolisation [5]. These complications can therefore be mitigated by maintaining a short-term PFCL tamponade inside the

ĥ	e Se	Case no. Age Sex Pre-operative BCVA	Tumor location	Extent of RD Tumor (Clock hours) height (mm)	Tumor height (mm)	Maximal basal diameter (mm)	Maximal basal Timing of PFCL/ diameter (mm) Plaque removal (days)	Timing of SO removal (months)	Post- operative BCVA	Central macular thickness (µm)	Duration of follow-up (months)
28	58 M	20/1200	Inferior	9	8.5	11	m	m	20/80	245	15
30	ш	CF	Temporal	10	8.1	11.8	c	4	20/200	191	17
55	Σ	20/1200	Supero-nasal	Ø	10	13	ſ	9	20/120	232	21
65	Σ	20/600	Inferior	9	7.8	10	c.	c	20/300	217	15

Table 1 Characteristics of patients that underwent choroidal melanoma endoresection with short-term PFCL tamponade

BCVA best corrected visual acuity; PFCL perfluorocarbon liquid; RD retinal detachment; SO silicone oil

eye for a few days. At the time of PFCL removal, a small but stable blood clot had formed over the tumor bed in all our cases which prevented rebleeding, and presumptively protected from systemic air embolization, during SO injection (Fig. 1D). Furthermore, any bleeding that occurred postoperatively after endoresection became confined to the retrolental space or resulted in hyphema which was easily washed away at the time of PFCL removal.

Different ocular oncologists have different approaches as regards to perioperative radiotherapy as adjuvant or neoadjuvant treatment to choroidal melanoma endoresection. At one end, some authors believe that there is little benefit from additional radiotherapy and that this leads to unnecessary radiation maculopathy/optic neuropathy [1, 11], while at the other end, others reported the concomitant use of both neoadjuvant and adjuvant radiotherapy [4]. This could be due to the different indications of endoresection for different groups. Neoadjuvant radiotherapy, however, may prevent the systemic spread of viable tumor cells during endoresection, while adjuvant radiotherapy using brachytherapy may result in a lower rate of local recurrence especially when the basal diameter of the tumor exceeds 11 mm [4, 12]. The dose of radiation delivered was also different between studies and some groups only used adjuvant radiotherapy when tumor remnants were suspected to be adherent to the scleral bed [4, 13]. The presence or absence of microscopic tumor remnants, however, can be difficult to confirm intraoperatively. For these reasons, we therefore routinely use neoadjuvant (gamma knife radiosurgery) and adjuvant (ruthenium-106 brachytherapy) radiotherapy with endoresection. Regardless of the perioperative radiotherapy approach, however, it is unlikely to influence the use of short-term PFCL tamponade which can be either removed simultaneously with the plaque, or according to the surgeon's preference if no adjuvant brachytherapy is used.

Fig. 2 Post-operative follow-up of case 4 six months following silicone oil removal. **A** No evidence of macular traction or scarring. **B** No evidence of PVR, RD, or local tumor recurrence at the site of the pseudocoloboma. **C** Evidence of mild epiretinal membrane formation at the macula using optical coherence tomography but with no evidence of traction or retinal detachment. There is some interruption of the ellipsoid zone and external limiting membrane, but macular

thickness is within normal limits (insert)



There are a few concerns that arise with short-term PFCL tamponading. First, PFCL may be toxic to the retina and cause intraocular inflammation if used as a postoperative intraocular tamponade [14]. However, several studies have found it to be safe in the short-term, and the duration of PFCL tamponade used in our technique (3 days) is well below the duration reported in these studies [8, 9]. Furthermore, postoperative perfluoro*n*-octane tamponade may be safer than other types of PFCL [8]. Second, PFCL may drain away through the cut ends of vortex veins following endoresection [12], which may compromise its tamponading effect [11]. However, this is rare and we did not observe it with our technique. At the time of PFCL removal, there seemed to be no appreciable decrease in the level of intraocular PFCL. Even if absorbed, PFCL is also known to be well tolerated in the systemic circulation since it was originally used clinically as a blood substitute [12].

Some surgeons will perform a peripheral retinotomy with retinal lifting in cases where the melanoma does not invade the overlying retina [13]. We prefer to remove all the retinal tissue overlying the tumor to eliminate any residual tumor cells that may have invaded the retina, especially since it is not expected that the retina will function over the created coloboma. Moreover, a large peripheral retinotomy with retinal lifting may lead to a higher incidence of macular displacement following reattachment [15], and, particularly when done inferiorly, may be associated with a higher incidence of postoperative PVR and RD. Subretinal hemorrhage may also accumulate under the intact retina. Nevertheless, we believe that short-term PFCL tamponading may work well with either procedure. In fact, short-term PFCL tamponading in these cases may have the added benefit of preventing the accumulation of submacular hemorrhage and decreasing the incidence of postoperative PVR and inferior RD.

Conclusion

We propose that the use of a short-term PFCL tamponade following choroidal melanoma endoresection may result in a lower incidence of intraoperative and postoperative complications such as postoperative PVR and RD formation due to a possible lower risk of intraoperative and postoperative bleeding. Larger comparative studies with a longer follow-up period are needed to further evaluate the safety and efficacy of this new and promising technique.

Abbreviations

BCVA: Best corrected visual acuity; CRA: Central retinal artery; PFCL: Perfluorocarbon liquid; PPV: Pars plana vitrectomy; PVR: Proliferative vitreoretinopathy; RD: Retinal detachment; SO: Silicon oil.

Supplementary Information

The online version contains supplementary material available at https://doi. org/10.1186/s40942-022-00395-z.

Additional file 1: Video S1. Showing surgical steps of choroidal melanoma endoresection with short-term PFCL tamponade.

Acknowledgements

None

Author contributions

AGE drafted the manuscript and reviewed the literature. HSH treated the patients, performed the operations, and revised the manuscript. Both authors read and approved the final version of the manuscript.

Funding

The authors have no relevant financial disclosures.

Availability of data and materials

Data used in this study is available from corresponding author upon reasonable request.

Declarations

Ethics approval and consent to participate

This report was approved by Cairo University Research Ethics Committee and followed the tenets of the Declaration of Helsinki. No consent to participate was required as this was a retrospective study, but consent was obtained from the patients to publish this information and associated images.

Consent for publication

The patients signed a written informed consent to publish this information and associated images.

Competing interests

None.

Received: 26 May 2022 Accepted: 27 June 2022 Published online: 06 July 2022

References

- Konstantinidis L, Groenewald C, Coupland SE, Damato B. Long-term outcome of primary endoresection of choroidal melanoma. Br J Ophthalmol. 2014;98(1):82–5.
- Romano MR, Catania F, Confalonieri F, et al. Vitreoretinal surgery in the prevention and treatment of toxic tumour syndrome in uveal melanoma: a systematic review. Int J Mol Sci. 2021;22(18):10066.
- 3. Vidoris AAC, Maia A, Lowen M, et al. Outcomes of primary endoresection for choroidal melanoma. Int J Retina Vitreous. 2017;3:42.
- Biewald E, Lautner H, Gök M, et al. Endoresection of large uveal melanomas: clinical results in a consecutive series of 200 cases. Br J Ophthalmol. 2017;101(2):204–8.
- Rice JC, Liebenberg L, Scholtz RP, Torr G. Fatal air embolism during endoresection of choroidal melanoma. Retin Cases Brief Rep. 2014;8(2):127–9.
- Zanzottera EC, Marchese A, Bandello F, Coppola M. Intraocular perfluorodecalin and silicone oil tamponade (double filling) in the management of complicated retinal detachment: functional and anatomical outcomes using small-gauge surgery. Graefes Arch Clin Exp Ophthalmol. 2021. https://doi.org/10.1007/s00417-021-05395-7.

- Quiroz-Mercado H, Guerrero-Naranjo J, Agurto-Rivera R, et al. Perfluorocarbon-perfused vitrectomy: a new method for vitrectomy–a safety and feasibility study. Graefes Arch Clin Exp Ophthalmol. 2005;243(6):551–62.
- Mikhail MA, Mangioris G, Best RM, et al. Management of giant retinal tears with vitrectomy and perfluorocarbon liquid postoperatively as a shortterm tamponade. Eye. 2017;31(9):1290–5.
- Bottoni F, Bailo G, Arpa P, et al. Management of giant retinal tears using perfluorodecalin as a postoperative short term vitreo-retinal tamponade: a long term follow-up study. Ophthalmic Surg. 1994;25:365–73.
- Bartov E, Pennarola F, Savion N, et al. A quantitative in vitro model for silicone oil emulsification. Role of blood constituents. Retina. 1992;12(3 Suppl):S23–7.
- Damato B. Progress in the management of patients with uveal melanoma: the 2012 Ashton Lecture. Eye. 2012;26:1157–72.
- Joussen AM, Wong D. Egress of large quantities of heavy liquids from exposed choroid: a route for possible tumor dissemination via vortex veins in endoresection of choroidal melanoma. Graefes Arch Clin Exp Ophthalmol. 2015;253(2):177–8.
- García-Arumí J, Sararols L, Martinez V, Corcostegui B. Vitreoretinal surgery and endoresection in high posterior choroidal melanomas. Retina. 2001;21(5):445–52.
- 14. Singh J, Ramesh K, Wharton SB, et al. Perfluorodecalin-induced intravitreal inflammation. Retina. 2001;21:247–51.
- Houle O, You E, Hébert M, et al. Retinal displacement: providing new insights for retinal detachment surgery. J Ophthalmol. 2021;2021:9999797.

Publisher's Note

Springer Nature remains neutral with regard to jurisdictional claims in published maps and institutional affiliations.

Ready to submit your research? Choose BMC and benefit from:

- fast, convenient online submission
- thorough peer review by experienced researchers in your field
- rapid publication on acceptance
- support for research data, including large and complex data types
- gold Open Access which fosters wider collaboration and increased citations
- maximum visibility for your research: over 100M website views per year

At BMC, research is always in progress.

Learn more biomedcentral.com/submissions

